

Bioengineering 280A
Principles of
Biomedical Imaging

Fall Quarter 2008
Lecture 1

Goals of the Course

1. Develop a firm understanding of the fundamentals of medical imaging, including an appreciation for the common principles underlying the various modalities.
2. Gain a basic understanding of the physical principles underlying the major modalities, including X-ray, computed tomography, MRI, and ultrasound.

Basic Imaging



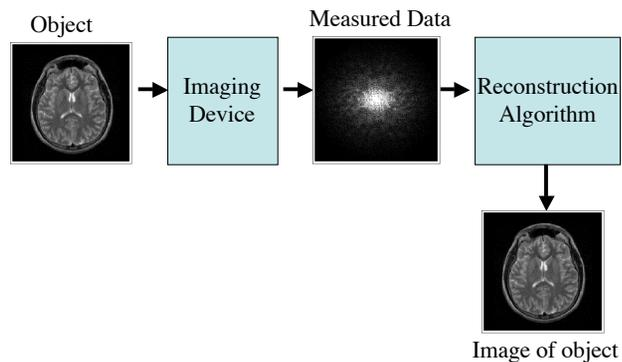

Brief History of Medical Imaging

- 1895 - Roentgen discovers X-rays
- 1942 - Dussik demonstrates transmission ultrasound in the brain.
- 1946 - Bloch and Purcell discover nuclear magnetic resonance (NMR)
- 1972 - Hounsfield develops the first computed tomography scanner.
- 1973 - Lauterbur invents magnetic resonance imaging (MRI)
- 1974 - Ledley develops the first whole body CT scanner.

X-Rays

8 November 1895, Wilhelm Conrad Roentgen discovers X-rays. Receives first Nobel Prize in Physics in 1901.

22 November 1895 X-ray of Mrs. Roentgen's hand.



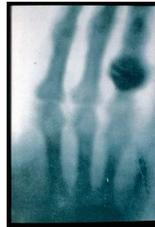

X-Ray



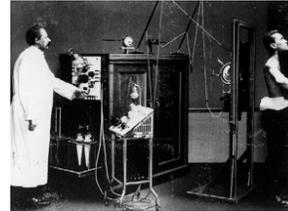

An early X-ray imaging system



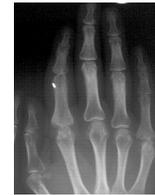

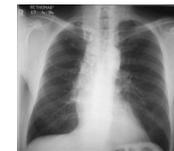

X-Ray



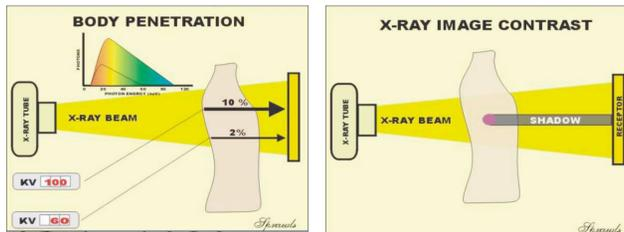

Computed Tomography

1917 Johann Radon establishes the mathematical framework for tomography, now called the Radon transform.



1963. Allan Cormack publishes mathematical analysis of tomographic image reconstruction. Is unaware of Radon's work.

1972 Godfrey Hounsfield develops first CT system. Unaware of either Radon or Cormack's work, develops his own reconstruction method.



1979 Hounsfield and Cormack receive the Nobel Prize in Physiology or Medicine.

Computed Tomography



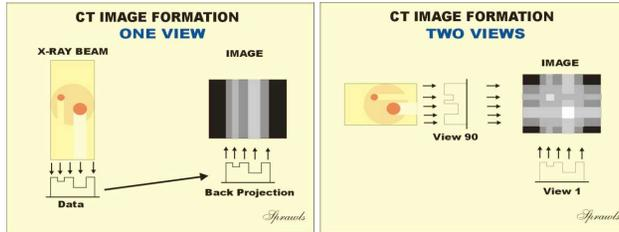

From <http://www.sprawl.org/resources/CTIMG/classroom.htm>

Computed Tomography



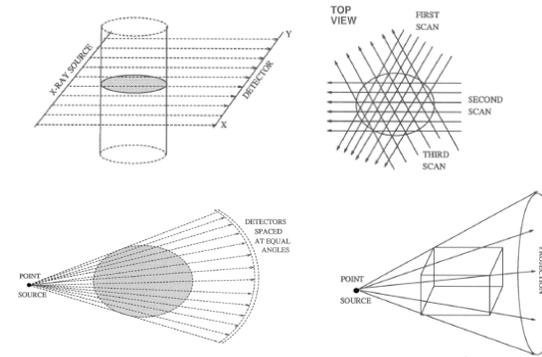

From http://www.sv.vt.edu/xray_ct/parallel/Parallel_CT.html

Computed Tomography



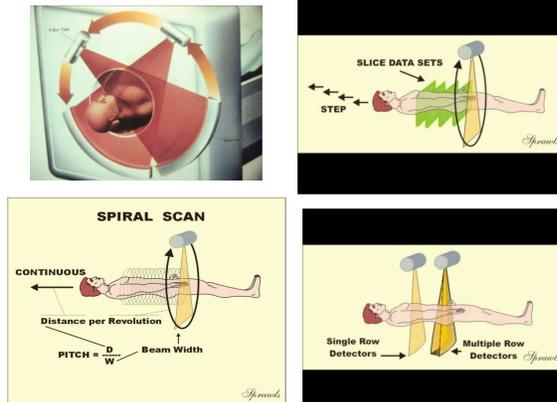

From <http://www.sprawl.org/resources/CTIMG/classroom.htm>

Computed Tomography

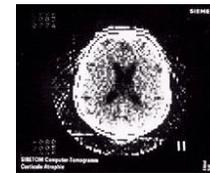

Image from Siemens Siretom CT scanner, circa 1975. 128x128 matrix.



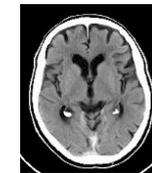

Modern CT image acquired with a Siemens scanner. 512x512 matrix.



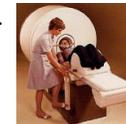

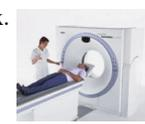

Computed Tomography



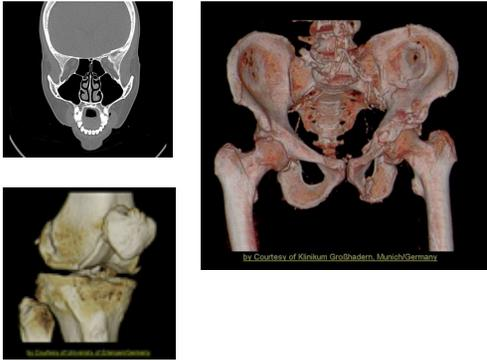

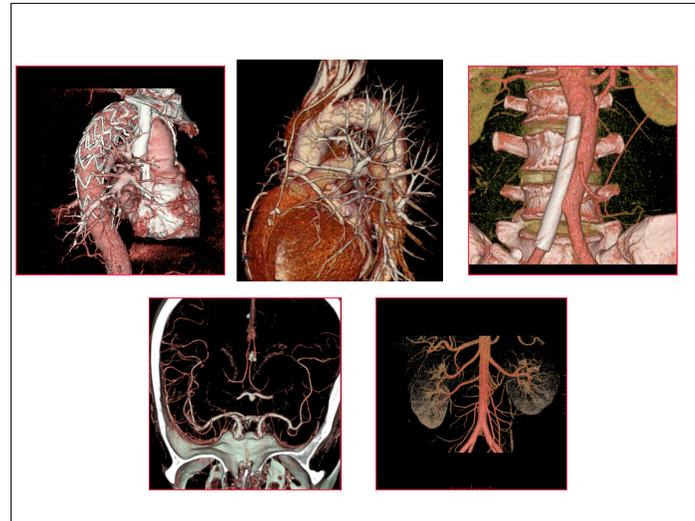

Virtual Colonoscopy As Good As Other Colon Cancer Screening Methods, Study Finds

ScienceDaily (Sep. 23, 2008) — CT colonography (CTC), known as virtual colonoscopy, is as accurate at screening for colorectal cancers and pre-cancerous polyps as conventional colonoscopy, the current screening standard, according to the National CT Colonography Trial, a nationwide multi-center study that included the San Francisco VA Medical Center.

Ads by Google [Advertisi](#)

Do I Need a Colonoscopy?
Learn About Colonoscopies, Colon Cancer Risk Factors, and Prevention
www.TabletPrep.com

Siemens Colonography
Non-Invasive Colonoscopies Using Advanced Technology From Siemens
www.usa.siemens.com/CT

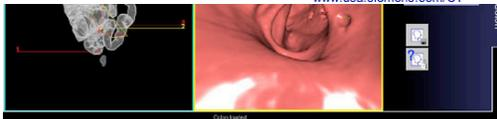

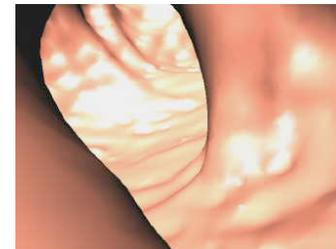

History of Ultrasound



1942 Dr. Karl Theodore Dussik
Transmission ultrasound
investigation of the brain
First published work on medical
ultrasonics.

History of Ultrasound

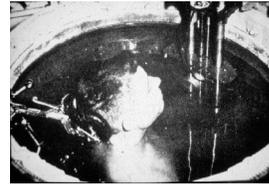

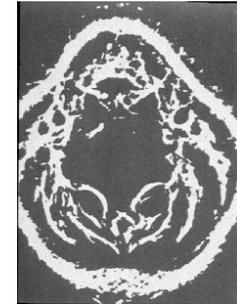

Holmes and Howry, 1955
Subject submerged in water tank
to achieve good acoustic coupling.
Image of normal neck.

History of Ultrasound



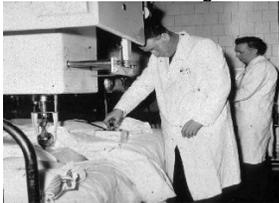

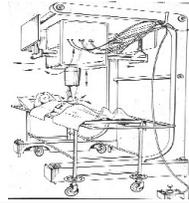

Automatic scanner, Glasgow, ca
1959. Image shows twin gestation
sacs (s) and bladder (B).



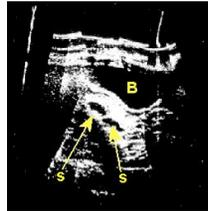

Ultrasound Systems



Acuson Sequoia



Sonosite 180



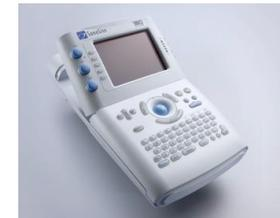

Doppler Ultrasound



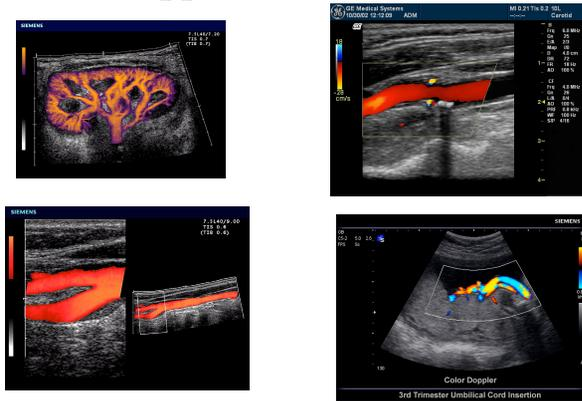

3D Ultrasound



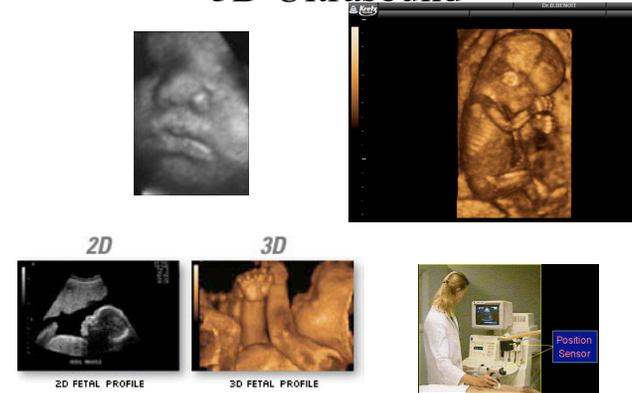

History of MRI



1946: Felix Bloch (Stanford) and Edward Purcell (Harvard) demonstrate nuclear magnetic resonance (NMR)



1973: Paul Lauterbur (SUNY) published first MRI image in Nature.

History of MRI

Late 1970's: First human MRI images

Early 1980's: First commercial MRI systems

1993: functional MRI in humans demonstrated

Clinical MRI System



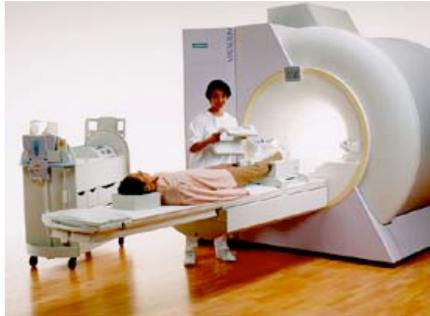

3 Tesla Magnet at UCSD



MRI System Block Diagram

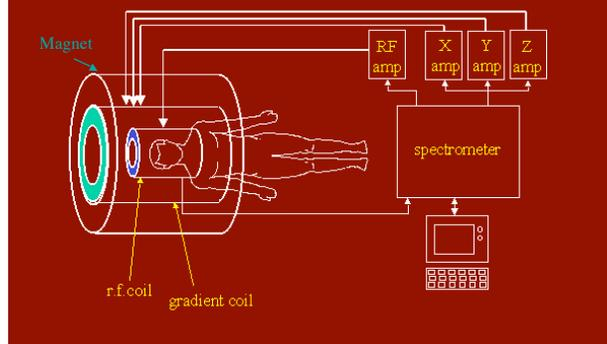

Image from <http://www.fmrib.ox.ac.uk/~stuart/lectures/lecture1/>

Image Contrast



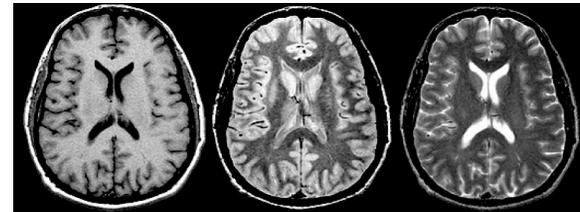

T₁-weighted

Density-weighted

T₂-weighted

Image from Rick Buxton

MR Angiography

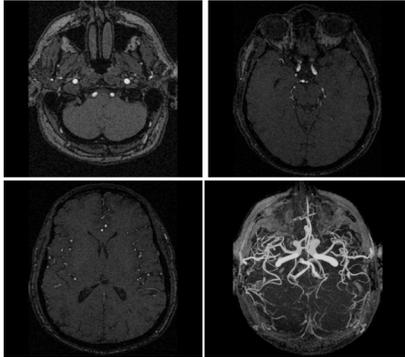

Image from R. Buxton

Perfusion Imaging with ASL

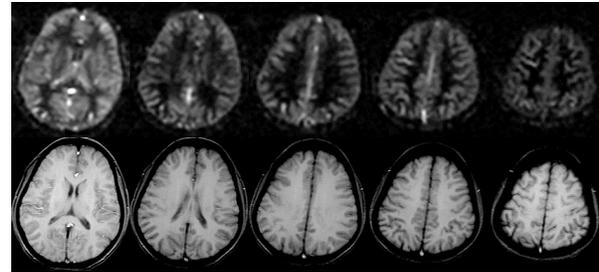

Image from E.C. Wong

Cardiac Imaging



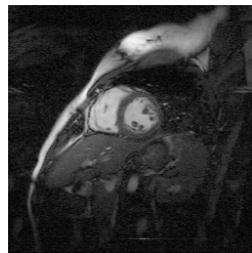

Image from <http://www.bidmc.harvard.edu/cmri/smash/smash.html>

Cardiac Tagging

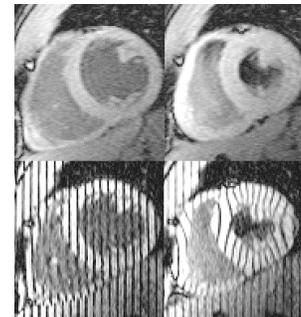

Image from <http://www.mri.jhu.edu/~emcveigh/LabIntro/tagging.html>

Functional MRI

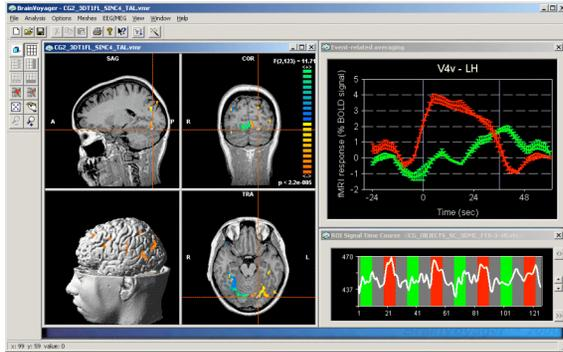

Image from <http://www.brainvoyager.de/>

Diffusion Tensor Imaging

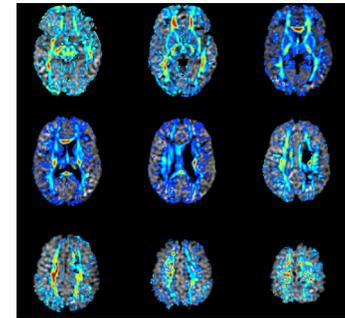

Image from L. Frank

MR Microscopy

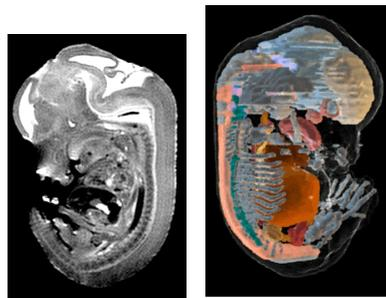

Image from <http://mouseatlas.caltech.edu/>

MR Spectroscopy

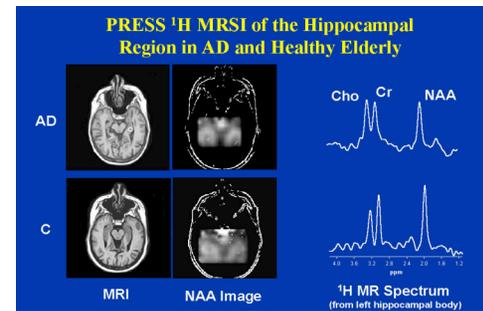

Image from <http://www.sf.med.va.gov/mrs/ad/result.htm>

Molecular Imaging



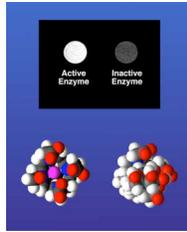

EgadMe labels regions positive for beta-gal expression

Fluorescence (GFP)



MRI



Bright field



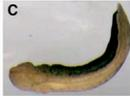

(fixed and stained)

Image from <http://quad.bic.caltech.edu/~meadegroup/smart%20contrast%20agents.htm>